squelette



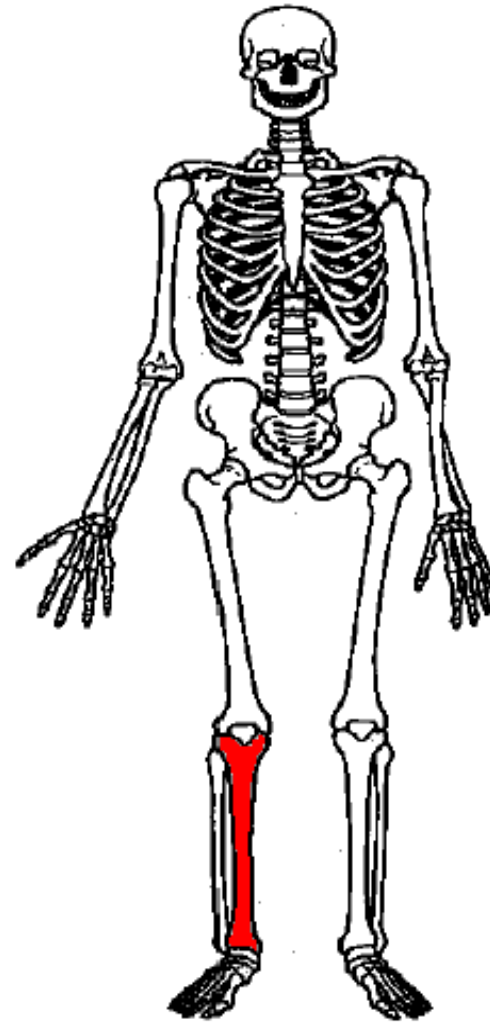

tibia



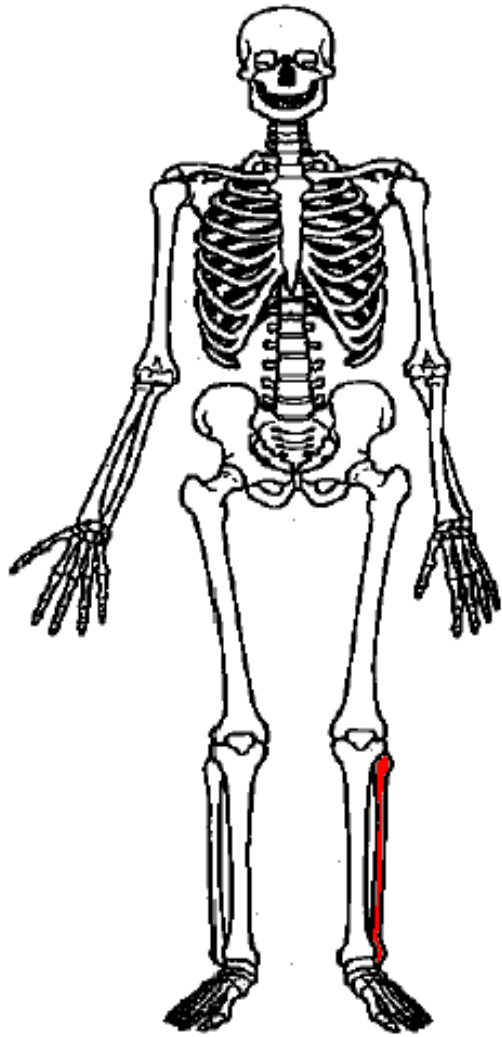

péroné



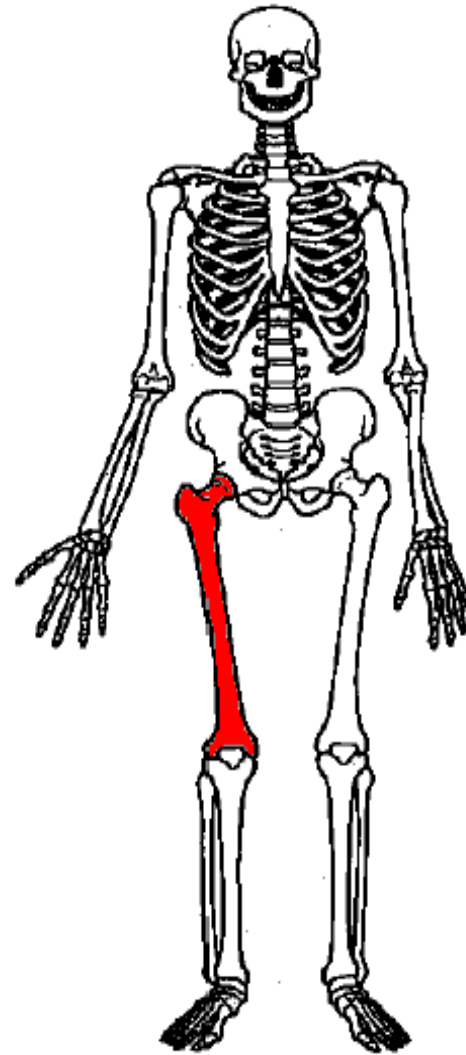

fémur



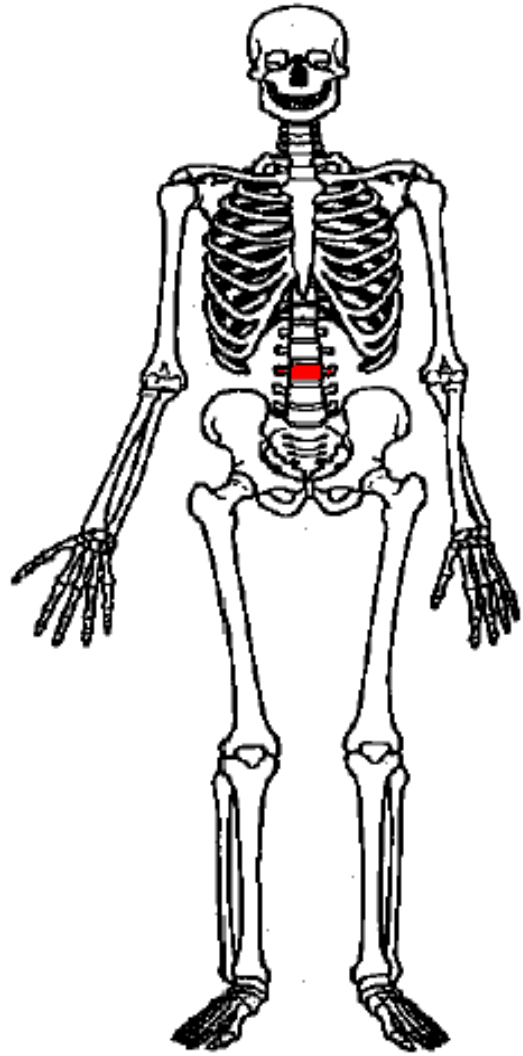

vertèbre



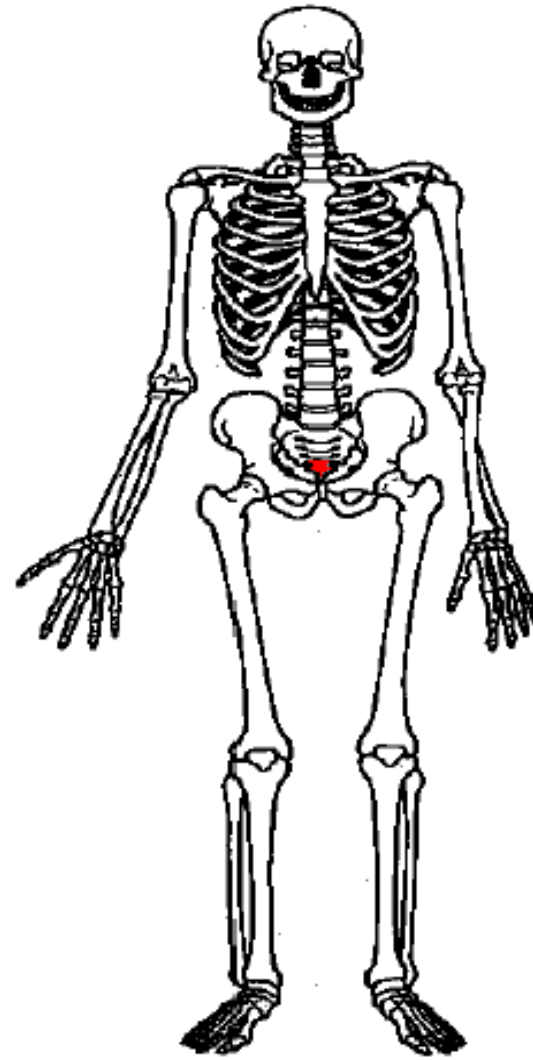

coccyx



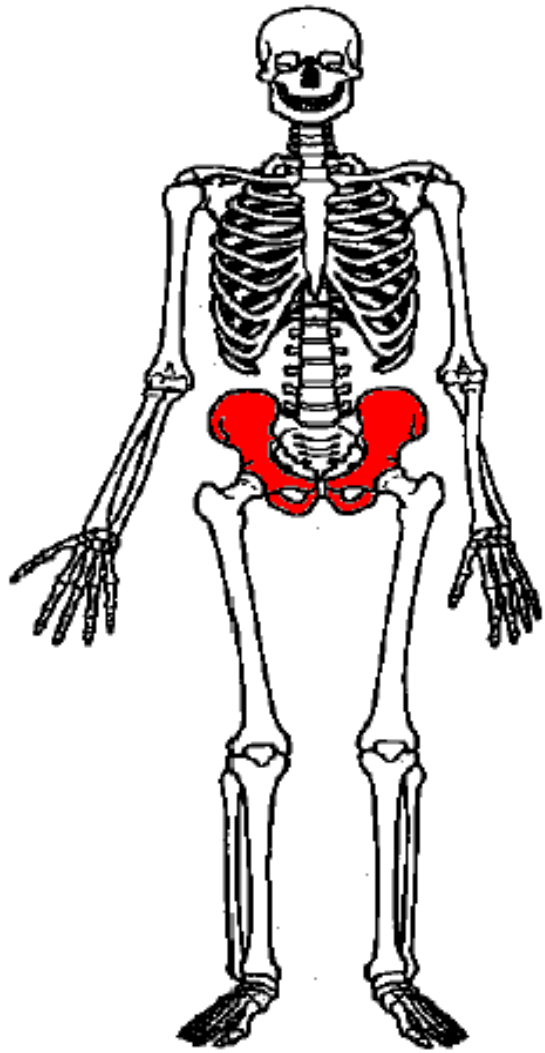

os iliaque



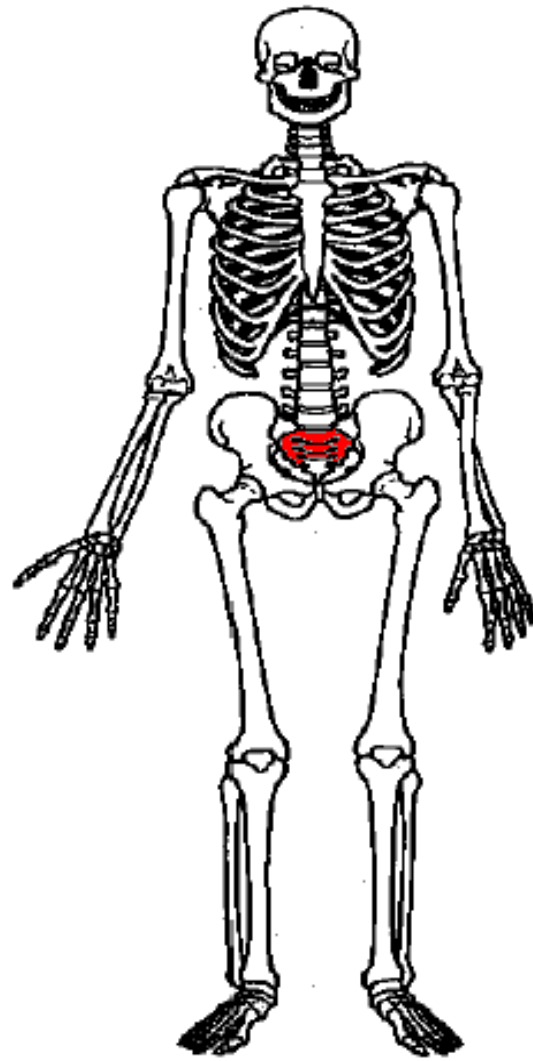

sacrum



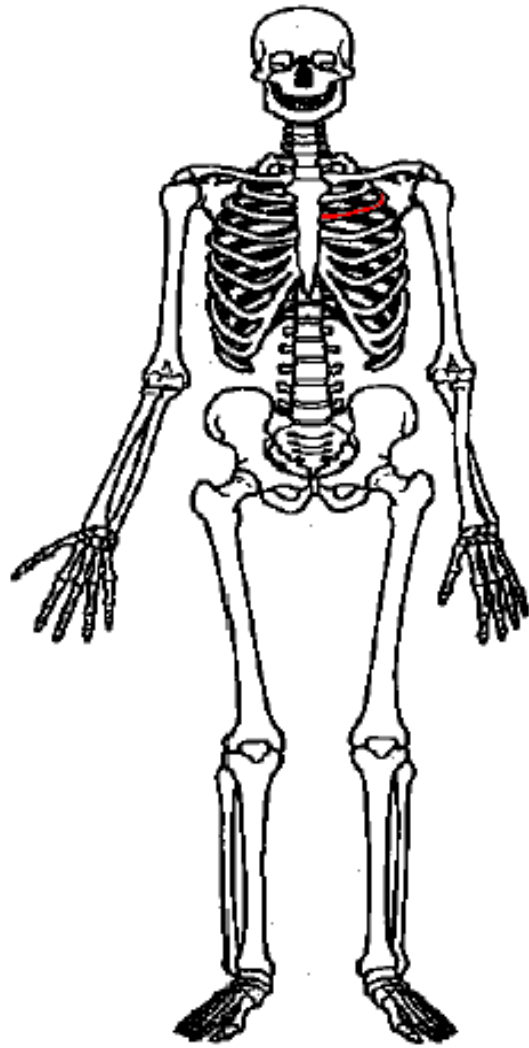

côte



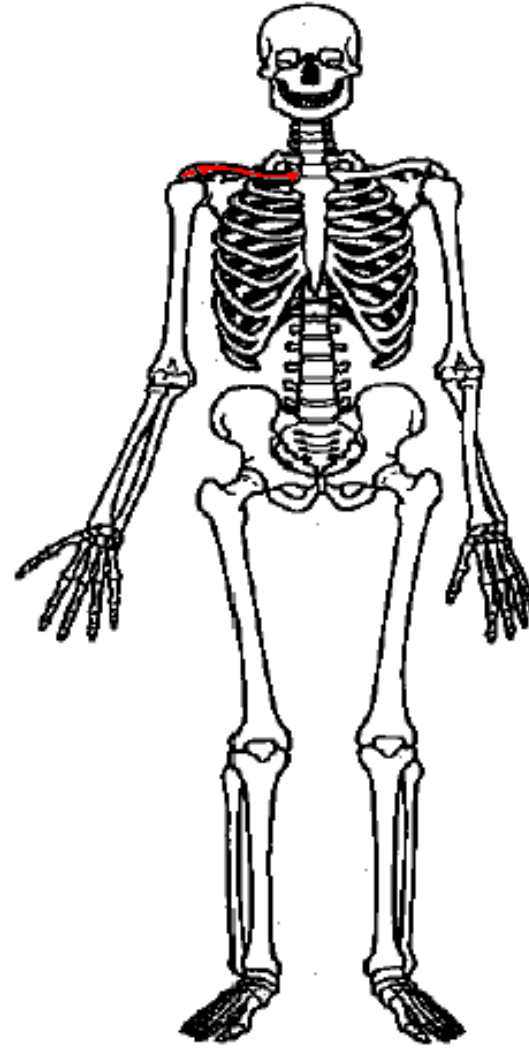

clavicule



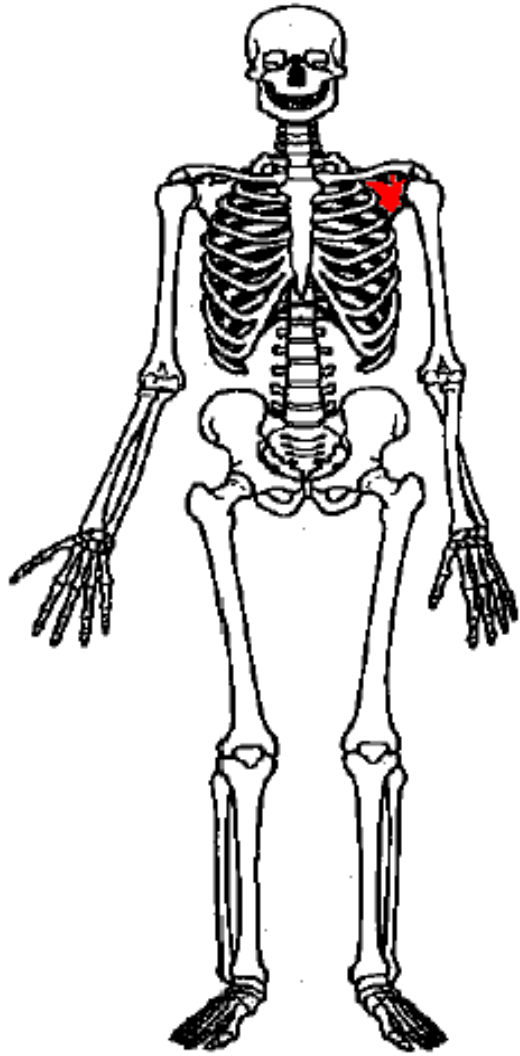

omoplate



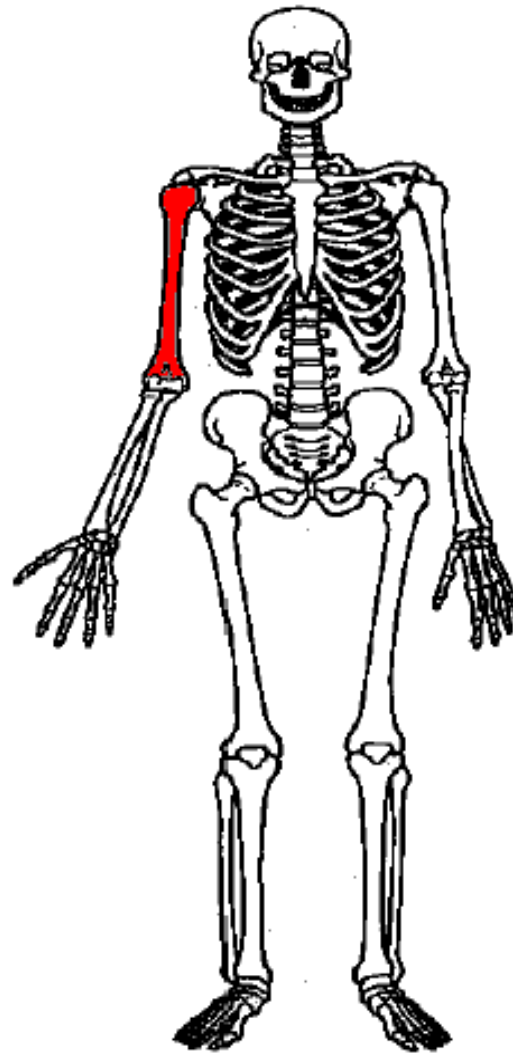

humérus



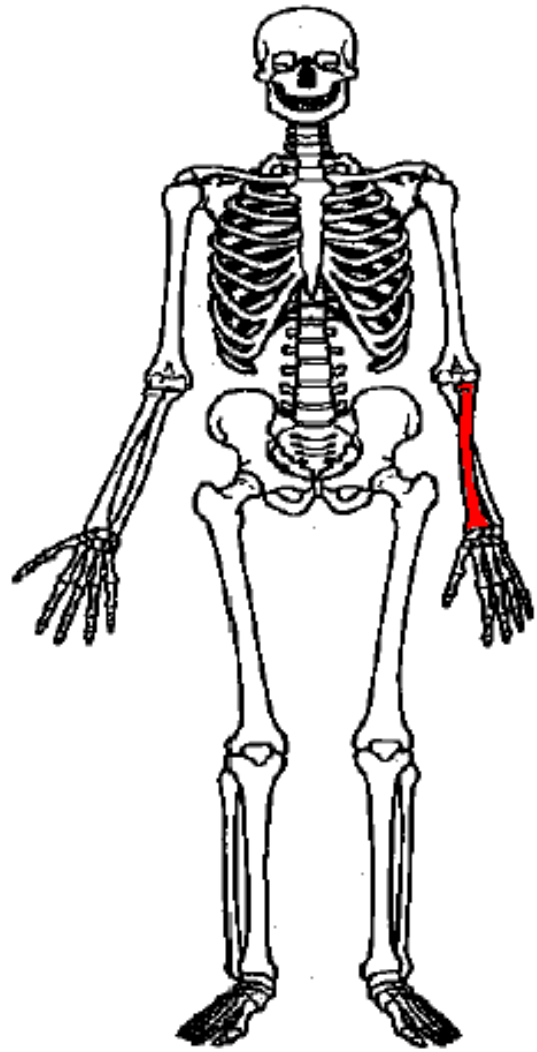

radius



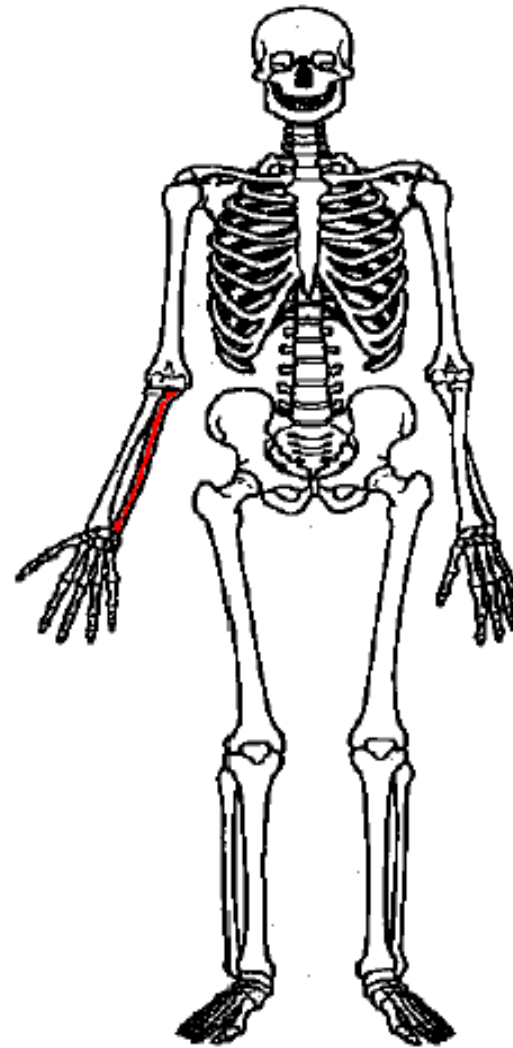

cubitus

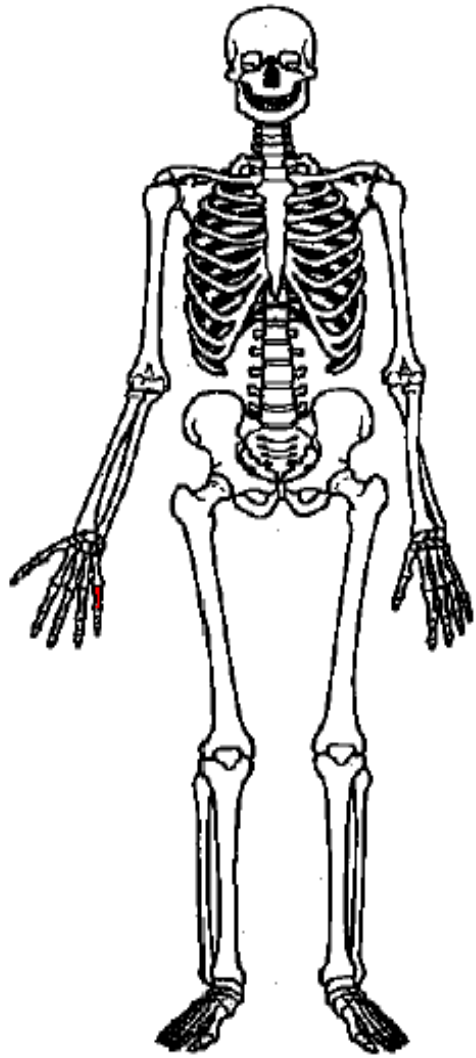

phalange

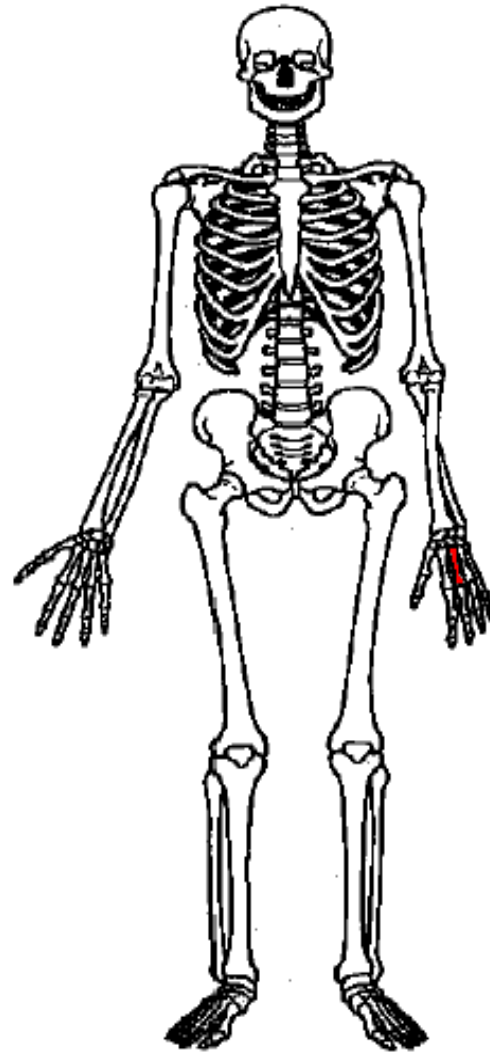

métacarpe

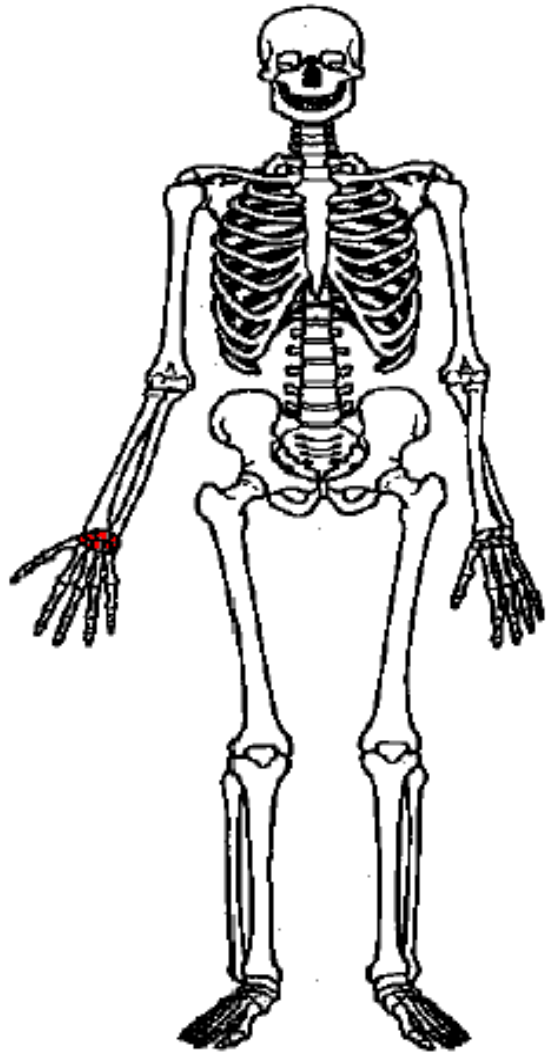

carpe



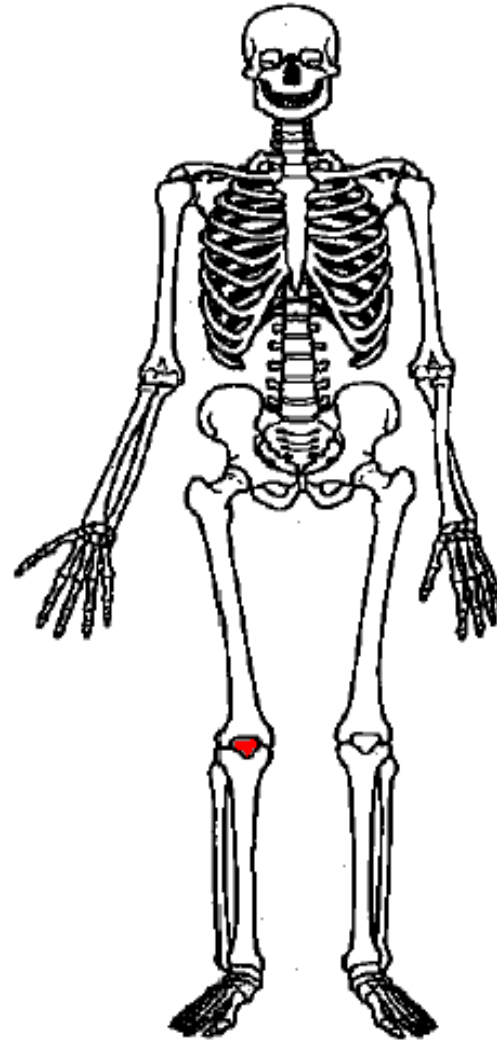

rotule



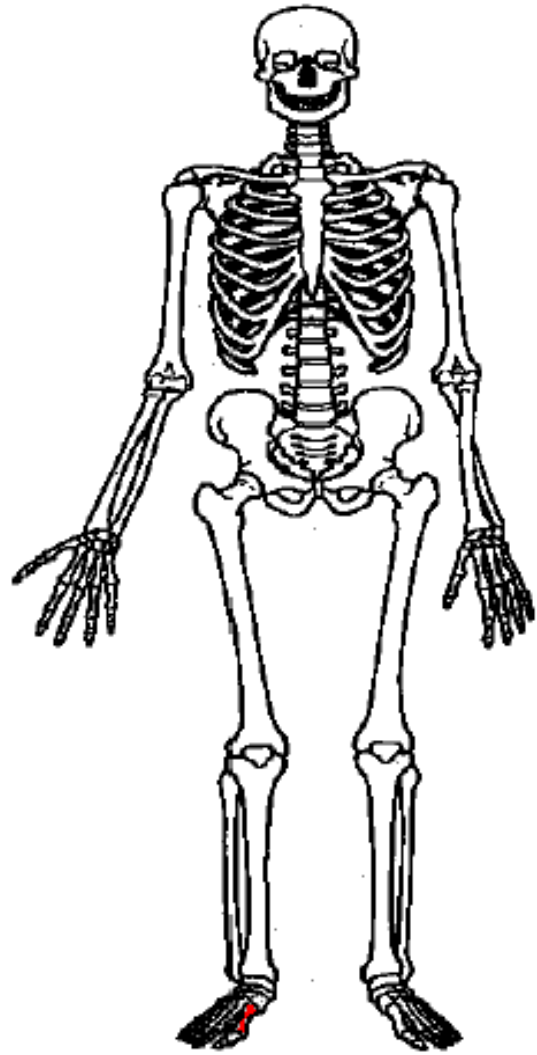

métatarse



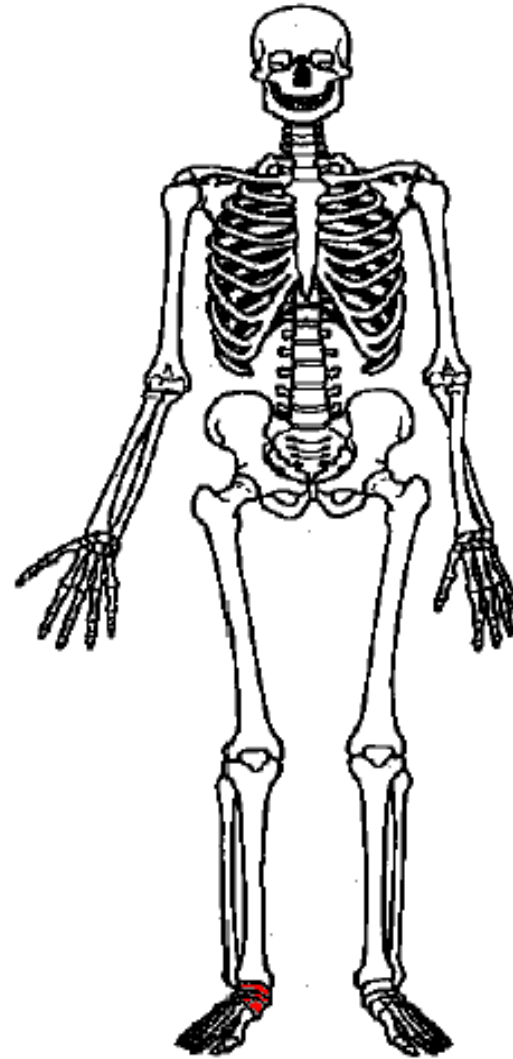

tarse



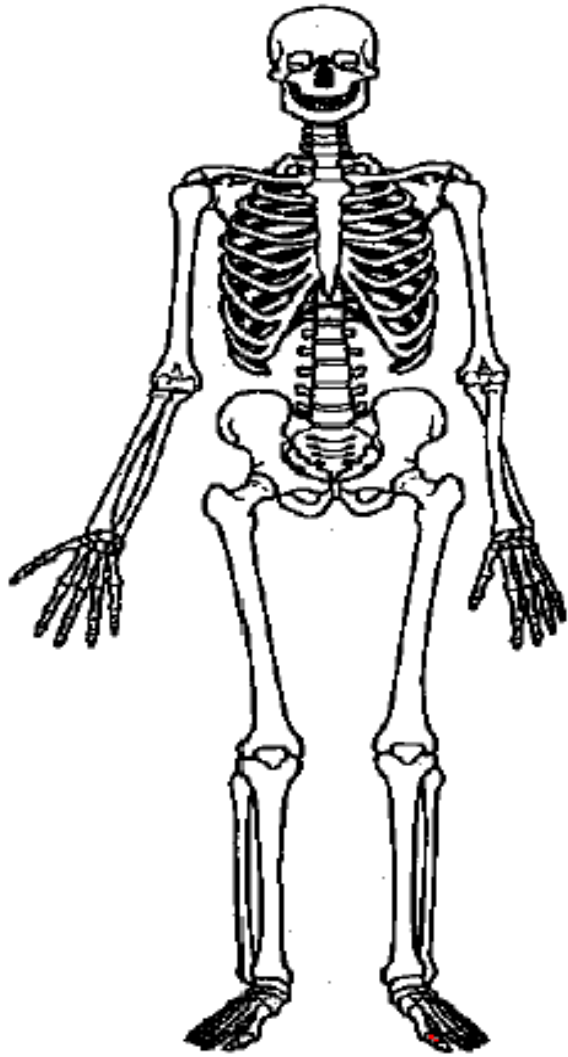

phalange



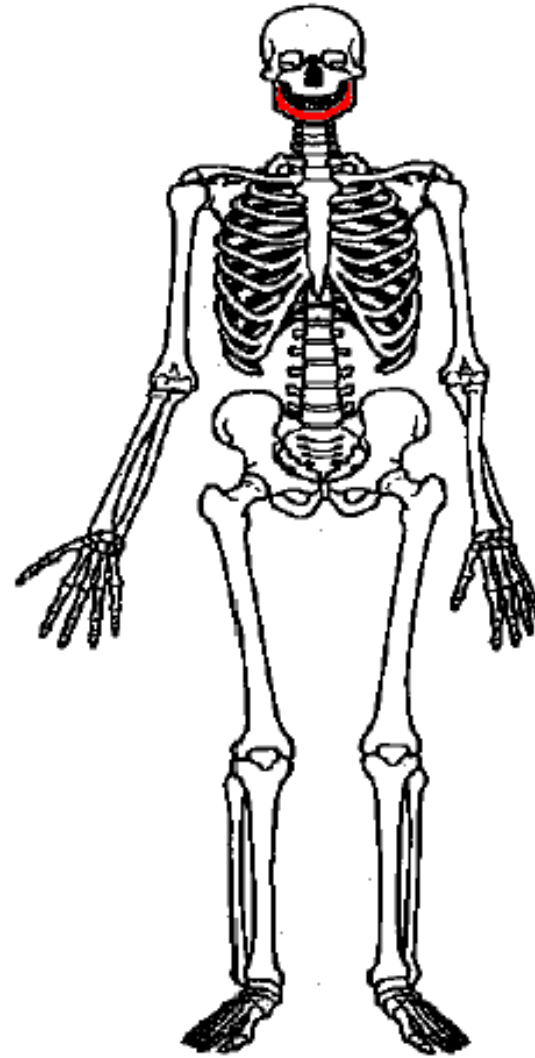

machoire inférieure



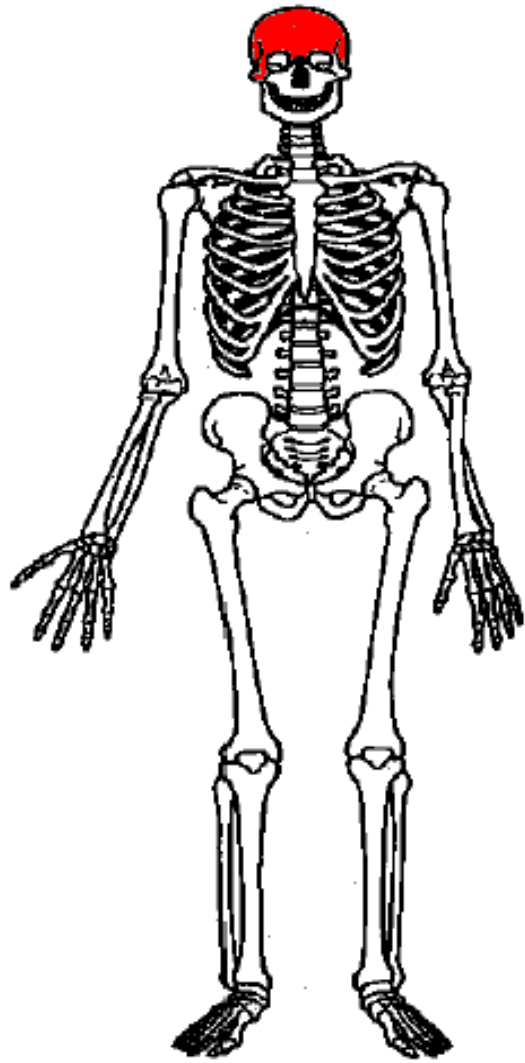

crâne



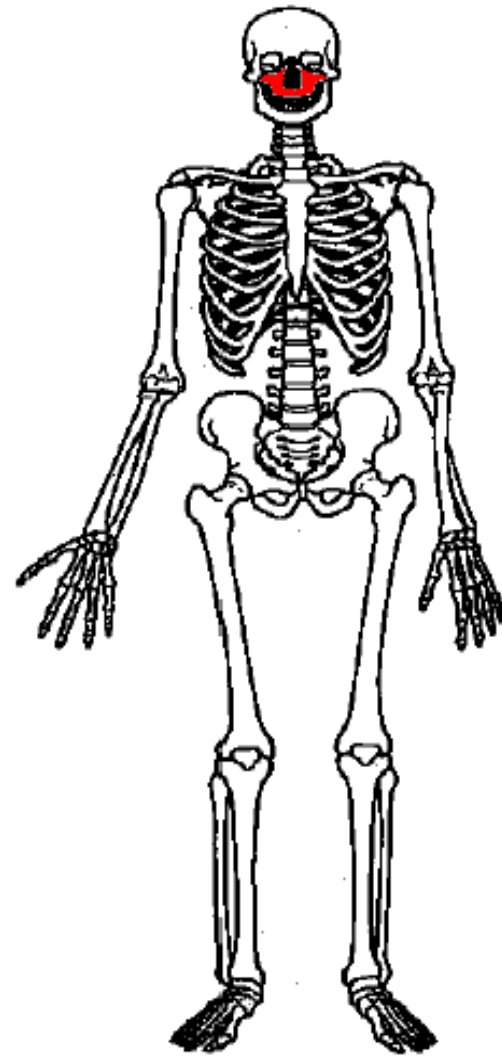

machoire supérieure



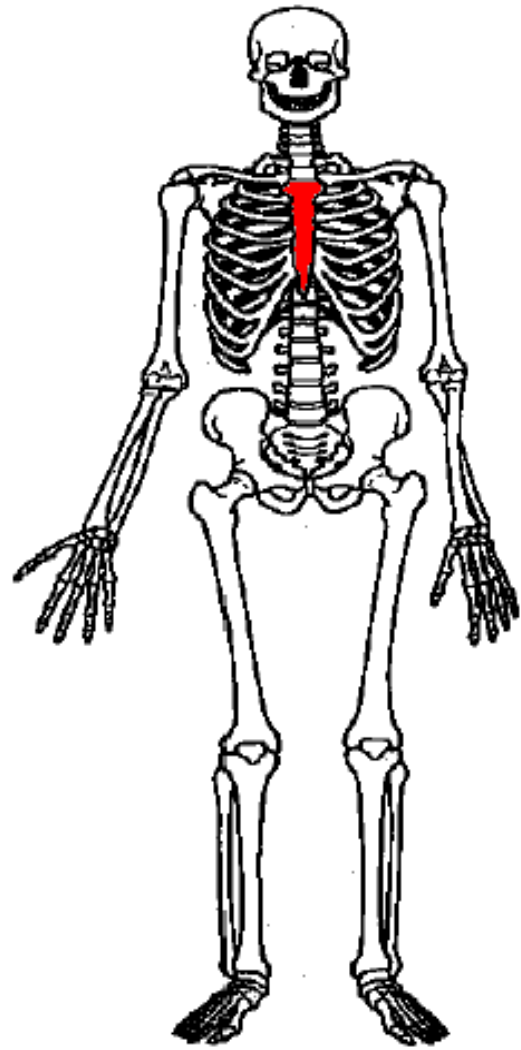

sternum